

FIGURE 1

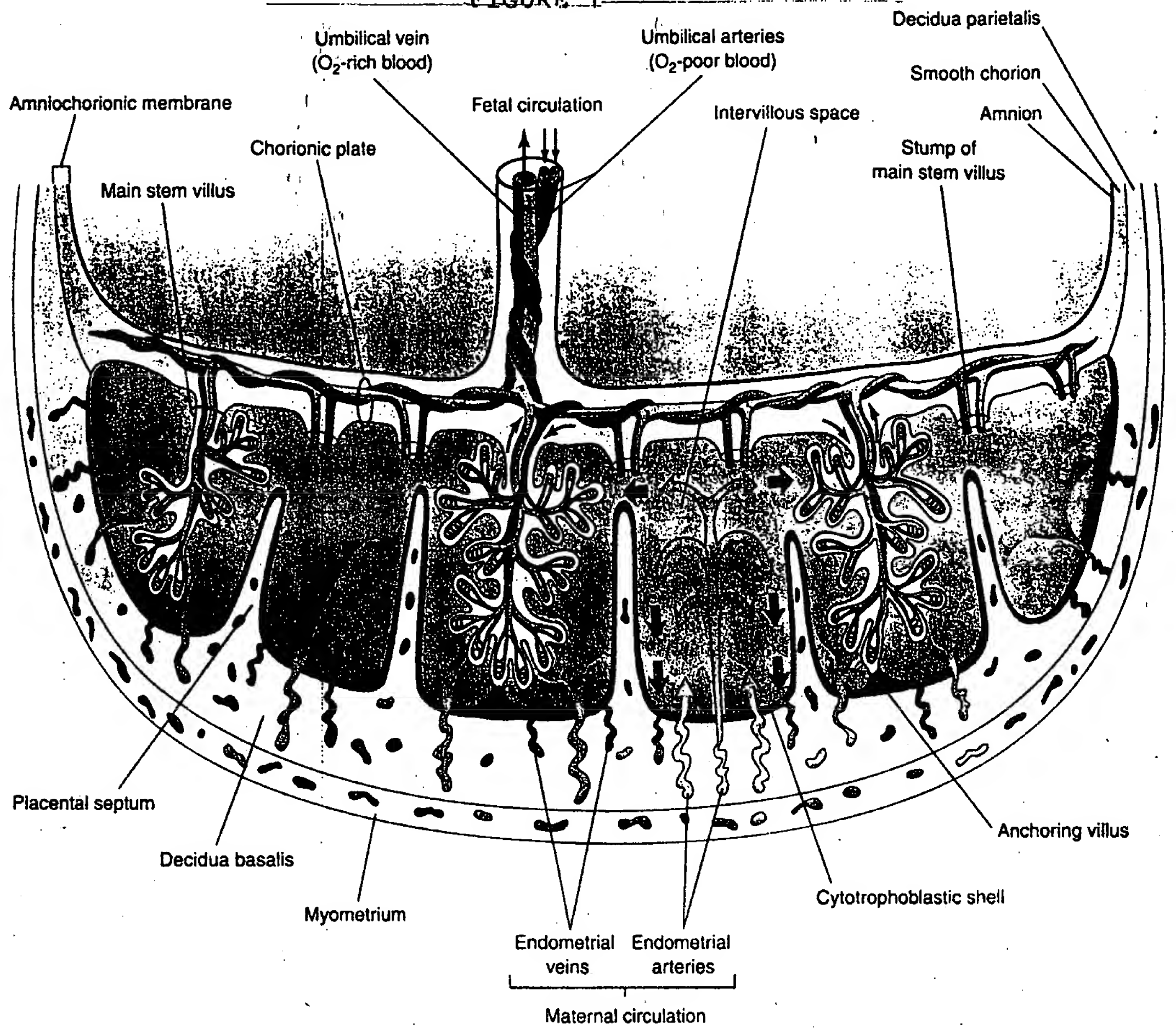

Figure 1. Transverse section of full-term placenta showing position of the amnion.

FIGURE 2

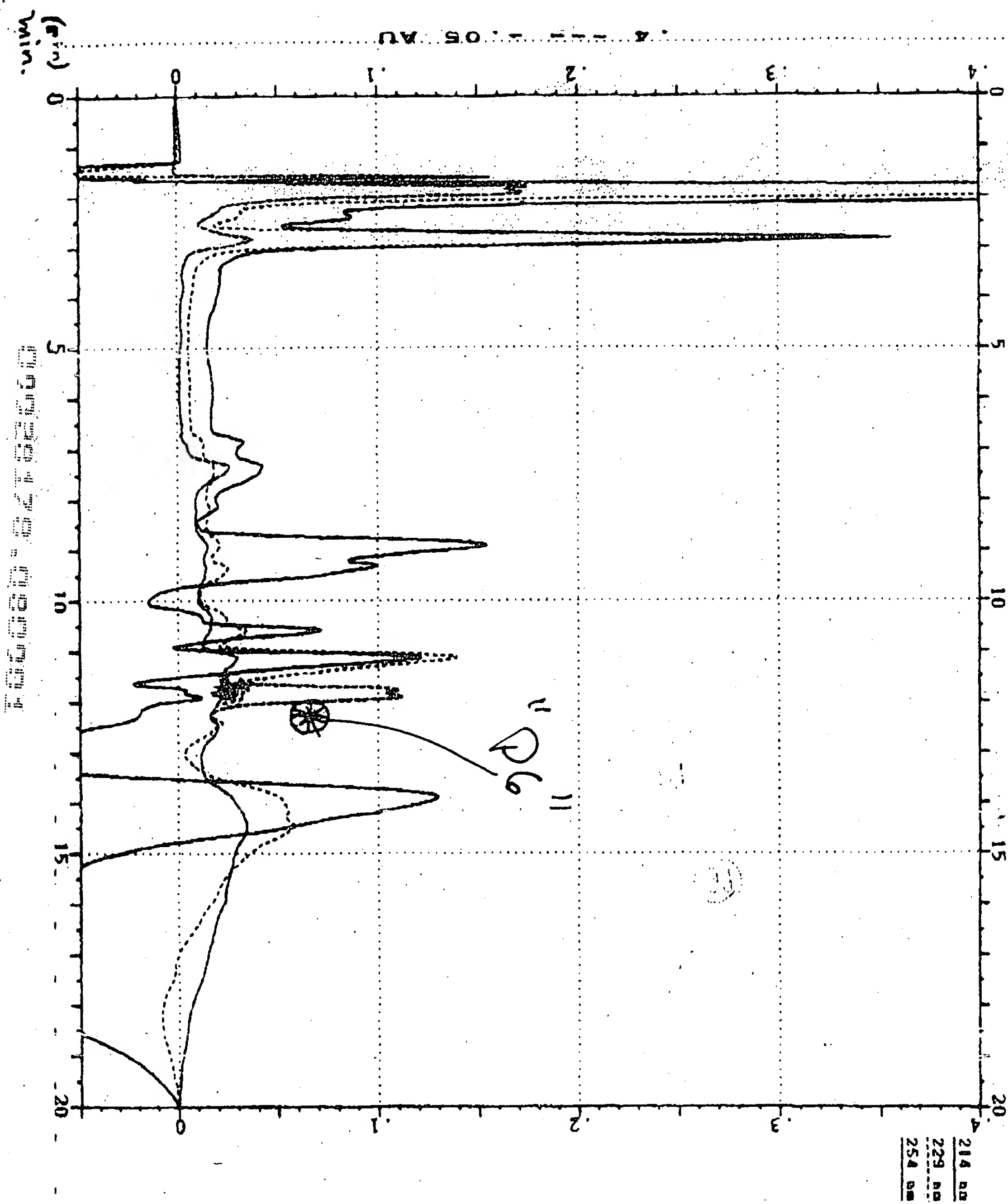

FIGURE 3

